

Online Only Lectures – Encephalitis including West Nile and Rabies

Speaker: Allan Tunkel, MD

IDBR
INFECTIOUS DISEASE BOARD REVIEW
AUGUST 20-24
2022

Encephalitis including West Nile and Rabies

Allan R. Tunkel, MD, PhD, MACP
Professor of Medicine and Medical Science
The Warren Alpert Medical School of Brown University

6/6/2022

IDBR
INFECTIOUS DISEASE BOARD REVIEW
AUGUST 20-24
2022

Disclosures of Financial Relationships with Relevant Commercial Interests

- None

ENCEPHALITIS

Definitions

- Encephalitis
 - Inflammation of brain parenchyma with neurologic dysfunction
 - Gold standard is pathologic examination and testing of brain tissue
 - Usually based on clinical, laboratory, and imaging
- Encephalopathy
 - Altered consciousness (confusion, disorientation, behavioral changes, cognitive impairment) ± inflammation
 - Usually metabolic or toxic conditions

ENCEPHALITIS

Epidemiology

- ~20,000 cases annually in US
- >1 million cases annually worldwide
 - Rabies
 - Measles
 - Japanese encephalitis virus

ENCEPHALITIS

Etiology

- California Encephalitis Project (CEP) reviewed 1,570 cases over 7-year period (CID 2006;43:1565)
- Confirmed or probable etiology in 16%
 - 69% viral
 - 20% bacterial
 - 7% prion
 - 3% parasitic
 - 1% fungal
- Possible etiology in 13%

ENCEPHALITIS

Etiology

- Australian Childhood Encephalitis Study (CID 2020;70:2517)
- 287 children with confirmed encephalitis
- 57% infectious (confirmed/probable)
- 25% immune-mediated
- 17% unknown

Online Only Lectures – Encephalitis including West Nile and Rabies

Speaker: Allan Tunkel, MD

Reasons Etiology not Identified

- Undiscovered pathogens
- Uncommon presentation by common pathogens
- Common presentation by uncommon pathogens
- Wrong test
- Wrong sample
- Wrong timing
- Not an infection

General Approach

- Can't test for everything
- Epidemiologic and clinical clues
- General diagnostic studies
- Neuroimaging clues
- Consider noninfectious etiologies

Tunkel et al. Clin Infect Dis 2008;47:303

Venkatesan et al. Clin Infect Dis 2013;57:1114

CASE #1

- 80-year-old man presents with a several day history of fever, headache, and personality change with progression to confusion
- On exam, temperature is 101°F; he is disoriented and unable to follow commands
- CT scan of the head without contrast is negative
- CSF analysis reveals a WBC of 80/mm³ (95% lymphs), glucose 70 mg/dL (serum 100 mg/dL), protein 120 mg/dL; Gram stain is negative

CASE #1

- Acyclovir is initiated
- MRI with gadolinium reveals enhancement in the left temporal lobe
- Results of initial cerebrospinal fluid (CSF) polymerase chain reaction (PCR) for HSV-1 and HSV-2 return negative
- After 3 days, the patient is now oriented to name and follows simple commands

QUESTION #1

What is the next step in the management of this patient?

- A. Perform a brain biopsy of the left temporal lobe
- B. Obtain new CSF for HSV PCR testing
- C. Send serum for HSV IgG antibodies
- D. Repeat brain MRI
- E. Discontinue acyclovir

ANSWER #1

What is the next step in the management of this patient?

- A. Perform a brain biopsy of the left temporal lobe
- B. Obtain new CSF for HSV PCR testing
- C. Send serum for HSV IgG antibodies
- D. Repeat brain MRI
- E. Discontinue acyclovir

Online Only Lectures – Encephalitis including West Nile and Rabies

Speaker: Allan Tunkel, MD

Herpes Simplex Encephalitis

- Epidemiology
 - Among the most severe of all human viral infections of brain; >70% mortality with no or ineffective therapy
 - Accounts for 10-20% of encephalitis viral infections
 - Occurs throughout the year and in patients of all ages
 - Increased risk in those with defects in TLR3 pathway?
 - Majority in adults caused by HSV-1
- Clinical features
 - Fever, personality change, dysphasia, autonomic dysfunction

Herpes Simplex Encephalitis

- Electroencephalography
 - Sensitivity of ~84%
 - Periodic lateralizing epileptiform discharges (PLEDs)
- Neuroimaging
 - Computed tomography (lesions in 50-75% of patients)
 - Magnetic resonance imaging (>90% of cases)
- Brain biopsy
 - Inflammation with widespread hemorrhagic necrosis
 - Intranuclear inclusions (50% of patients)
 - Reserve for patients not responding to acyclovir therapy



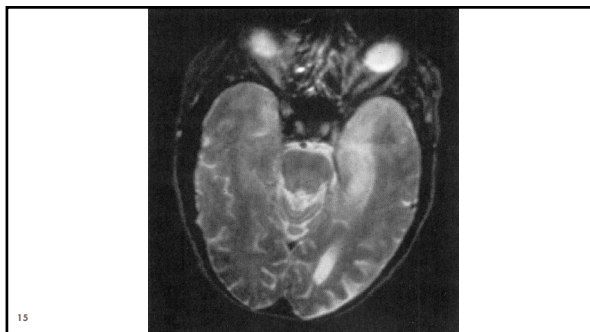

Herpes Simplex Encephalitis

- Cerebrospinal fluid (CSF) findings
 - Lymphocytic pleocytosis (mean of 100 cells/mm³)
 - Presence of red blood cells (25% never have RBCs)
 - Elevated protein
 - Normal in 5-10% of patients on first evaluation
- CSF Polymerase Chain Reaction
 - Sensitivity 98%
 - Specificity 94%
 - Positive predictive value 95%
 - Negative predictive value 98%
 - If negative, may need new CSF sample in 3-7 days

Herpes Simplex Encephalitis

- Acyclovir is the antiviral agent of choice
 - Mortality of 19% at 6 months
 - Mortality of 28% at 18 months
 - Morbidity ~50%
- Dosage in adults is 30 mg/kg/day in 3 divided dosages (in those with normal renal function) for 14-21 days
- No added benefit on oral valacyclovir (3-month course) after standard course of acyclovir

Other Herpesviruses

- Varicella-zoster virus
 - Can occur without rash (zoster sine herpette)
 - Focal neurologic deficits and seizures
 - CSF antibodies and PCR; CSF PCR has potentially low sensitivity
 - MRI/MRA large vessel vasculitis and ischemia
 - Acyclovir (however, no controlled studies) + ?corticosteroids (if vasculopathy)
- Epstein-Barr virus
 - Encephalitis and/or transverse myelitis
 - Serologic testing; CSF PCR (may have false-positives)
 - Corticosteroids?

Online Only Lectures – Encephalitis including West Nile and Rabies

Speaker: Allan Tunkel, MD

Other Herpesviruses

- Human herpesvirus 6
 - Immunocompromised patients, but seen in children
 - CSF PCR (sensitivity >95%); high rate of detection in healthy adults (PPV only 30%)
 - Ganciclovir or foscarnet
- B virus
 - Bite or scratch from old world primates (macaques)
 - Vesicular eruption at site; neurologic disease in 3-7 days
 - Culture and PCR at site of bite; CSF PCR
 - Prophylactic valacyclovir
 - Therapy: acyclovir, valacyclovir, or ganciclovir

Other Herpesviruses

- Cytomegalovirus
 - Immunocompromised (especially HIV)
 - Evidence of widespread disease
 - CSF PCR (sensitivity 82-100%; specificity 86-100%)
 - MRI may reveal subependymal gadolinium enhancement and non-specific white matter changes
 - Ganciclovir + foscarnet

CASE #2

- 72-year-old man presents in late August with complaints of fever, chills, and weakness beginning 1 week earlier; on the day of admission, he becomes confused
- He lives in central New Jersey, where he and his wife have a horse farm; they often noted mosquito and tick bites
- On presentation, he is somnolent and unable to provide a complete history, although denies headache and stiff neck

CASE #2

- T 103.1°F, P 110, RR 16, BP 110/70 mmHg
- No rash or petechiae, neck supple, no adenopathy, lungs clear, heart without murmurs, abdomen normal
- On neurologic exam, he is oriented to person only. Cranial nerves intact. Motor strength 4/5 UE, and 3/5 LLE and 2/5 RLE. Sensation intact. Reflexes diminished in LE

QUESTION #2

Which of the following tests is most likely to establish the etiology of this patient's encephalitis?

- A. Serum IgM
- B. Serum polymerase chain reaction
- C. Cerebrospinal fluid IgM
- D. Cerebrospinal fluid polymerase chain reaction
- E. Brain MRI

ANSWER #2

Which of the following tests is most likely to establish the etiology of this patient's encephalitis?

- A. Serum IgM
- B. Serum polymerase chain reaction
- C. Cerebrospinal fluid IgM
- D. Cerebrospinal fluid polymerase chain reaction
- E. Brain MRI

Online Only Lectures – Encephalitis including West Nile and Rabies

Speaker: Allan Tunkel, MD

West Nile Virus (WNV) Encephalitis

- First US cases reported in 1999 in New York City
- Birds are main reservoirs
- Mosquito vector
- Other modes of transmission
 - Transplanted organs
 - Blood transfusions
 - Breast milk
 - Transplacental
 - Occupational

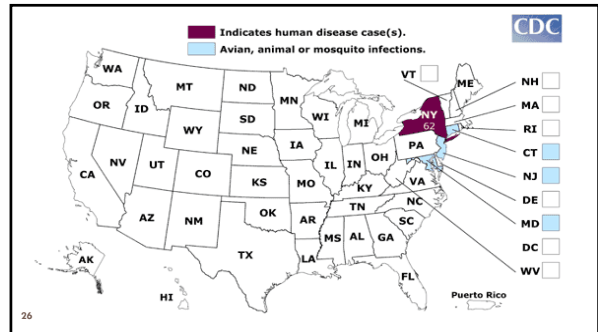

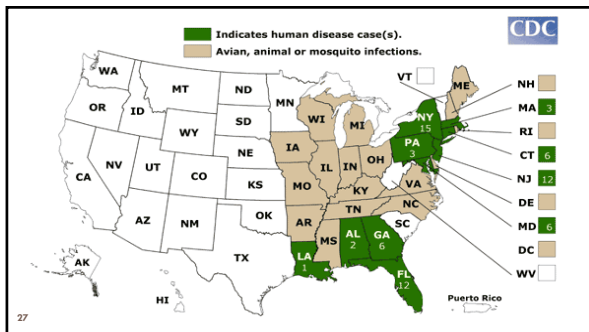

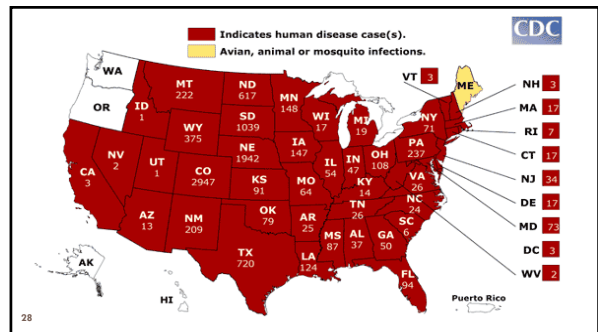

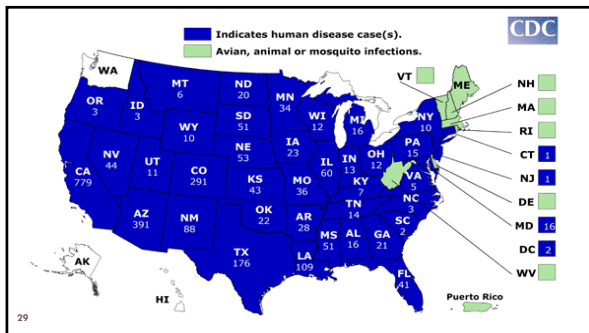

WNV Human Cases Reported To CDC

Year	Total Cases	Neuroinvasive	Deaths
2007	3630	1227	124
2009	720	386	32
2011	712	486	43
2012	5674	2873	286
2014	2122	1283	85
2018	2544	1594	137
2019	971	633	60
2021 (1/11/22)	2695	1855	191

Online Only Lectures – Encephalitis including West Nile and Rabies

Speaker: Allan Tunkel, MD

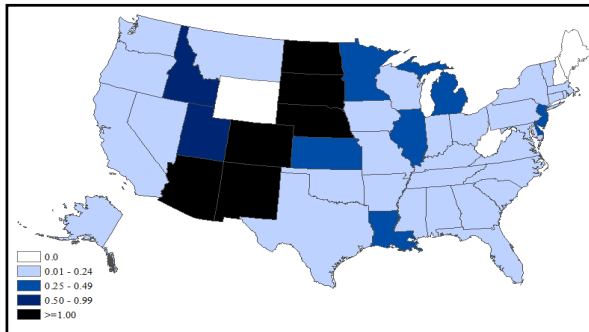

West Nile Virus Clinical Syndromes

- No clinical illness or symptoms (~80%)
- West Nile Fever (~20%)
- Severe WNV Disease (1 in 150)
 - Meningitis
 - Encephalitis/Meningoencephalitis
 - Poliomyelitis-like flaccid paralysis

West Nile Virus Encephalitis

- Diagnosis
 - Serum IgM antibody (8-14 days of illness onset)
 - CSF reveals lymphocytic pleocytosis and elevated protein; glucose is normal
 - CSF IgM (positive in >90%)
 - CSF PCR (<60% sensitivity)
 - Neuroimaging



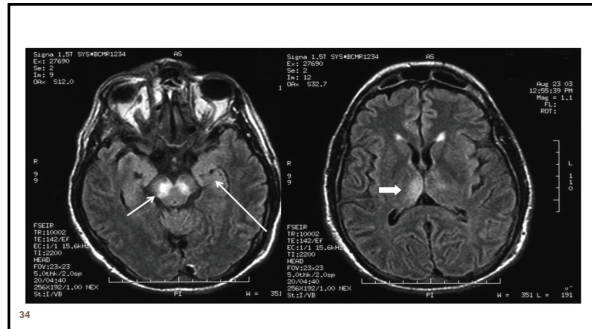

West Nile Virus Encephalitis

- Therapy
 - Supportive
 - Ribavirin, interferon alpha, and IVIG don't work

Other Arboviruses

- St. Louis encephalitis virus
 - Mosquito vector; bird reservoir
 - Endemic in western US; periodic outbreaks in eastern US
 - Urinary symptoms early; SIADH (one-third of cases)
 - Serology; CSF IgM
- Japanese encephalitis virus
 - Most common cause of mosquito-borne encephalitis worldwide (SE Asia, China, India, Nepal, Korea, Japan)
 - Mainly children; rice fields where vectors breed
 - Seizures and parkinsonian features; poliomyelitis-like flaccid paralysis
 - Serology; CSF IgM

Online Only Lectures – Encephalitis including West Nile and Rabies

Speaker: Allan Tunkel, MD

Other Arboviruses

- Powassan virus
 - Tick vector (*Ixodes scapularis* in NE); rodent reservoir; New England
 - Prevalence among animal hosts and vectors increasing
 - Parkinsonism, involvement of basal ganglia and thalamus common
 - Serology; CSF IgM; metagenomic sequencing
- Tickborne encephalitis virus
 - Tick vector, rodent reservoir; drinking unpasteurized milk or cheese; solid organ transplantation; rituximab
 - Eastern Russia, central Europe
 - Poliomyelitis-like paralysis
 - Serology; CSF IgM
 - Anti-TBE immune globulin for post-exposure prophylaxis

Other Arboviruses

- La Crosse virus
 - Mosquito vector; chipmunk and squirrel reservoir
 - Midwest and eastern US; woodlands
 - 2nd most common arbovirus in US
 - Serology; CSF IgM; SIADH (~20%)
- Eastern equine encephalitis virus
 - Mosquito vector; bird reservoir in North America; organ transplantation
 - Primarily Atlantic and Gulf coast states
 - Abrupt onset with fulminant course; seizures common
 - High case-fatality rate (50-70%)
 - Serologic testing
 - High CSF WBC count (>1000 cells/mm³)

Measles Virus

- Acute disseminated encephalomyelitis
 - Usually 1-2 weeks after the rash; incidence 1 per 1,000 infections
 - Fever, fatigue, headache, nausea, vomiting
- Inclusion body encephalitis
 - Unvaccinated children and adults; immunocompromised
 - Symptoms 1-6 months after exposure
 - Decreased consciousness, focal signs, seizures
- Subacute sclerosing panencephalitis
 - 6-10 years after infection (range 3-35 years)
 - Behavioral changes, cognitive impairment at presentation
 - Myoclonus, seizures, neurologic deterioration (coma and death) later

BioFire FilmArray

Bacteria	Viruses	Fungi
<i>Escherichia coli</i> K1	Cytomegalovirus	<i>Cryptococcus neoformans/gatti</i>
<i>Haemophilus influenzae</i>	Enterovirus	
<i>Listeria monocytogenes</i>	Herpes simplex virus 1	
<i>Neisseria meningitidis</i>	Herpes simplex virus 2	
<i>Streptococcus agalactiae</i>	Human herpesvirus 6	
<i>Streptococcus pneumoniae</i>	Human parechovirus	
	Varicella zoster virus	

Metagenomic Next-Generation Sequencing

- Consider for encephalitis cases in which no cause identified
- Allows unbiased or agnostic pan-species molecular diagnostics
- In one study of 204 patients (58 with meningitis or encephalitis), NGS identified an infectious cause in 22% not identified by clinical testing (Wilson et al. NEJM 2019;380:2327).
- Role in testing of enigmatic cases

CASE #3

- 36-year-old man is on a hiking trip in northern California and is bitten on his lower leg by a skunk
- Upon presentation, he is afebrile and has several puncture wounds on his right lower extremity
- You irrigate with wounds with soap and povidone iodine, and administer a tetanus booster
- He has never been vaccinated against rabies

Online Only Lectures – Encephalitis including West Nile and Rabies

Speaker: Allan Tunkel, MD

QUESTION #3

In addition to administration of rabies vaccine, what is the most appropriate management?

- A. Rabies immune globulin at the bite sites
- B. Rabies immune globulin in the deltoid muscle
- C. Rabies immune globulin in the buttocks
- D. Rabies immune globulin intraperitoneally
- E. Nothing further is indicated

ANSWER #3

In addition to administration of rabies vaccine, what is the most appropriate management?

- A. **Rabies immune globulin at the bite sites**
- B. Rabies immune globulin in the deltoid muscle
- C. Rabies immune globulin in the buttocks
- D. Rabies immune globulin intraperitoneally
- E. Nothing further is indicated

Rabies

- Transmitted by bite of infected animal
 - Dogs are principal vector (98% of cases) worldwide
 - May be transmitted after unrecognized bites by bats
- Rare and sporadic in US – 125 cases from 1960-2018
 - 36 (28%) attributed to dog bite during international travel
 - 89 acquired in US; 62 (70%) attributed to bats
- Worldwide in distribution (50,000-100,000 annual deaths)
- Incubation period 20-90 days



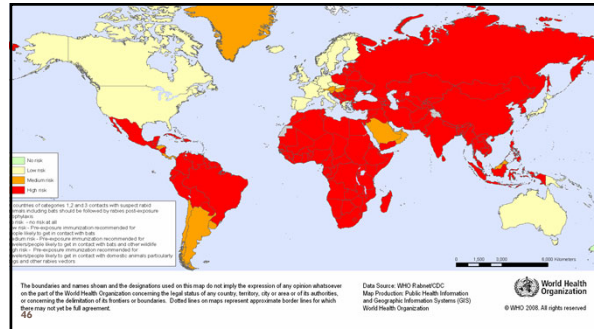

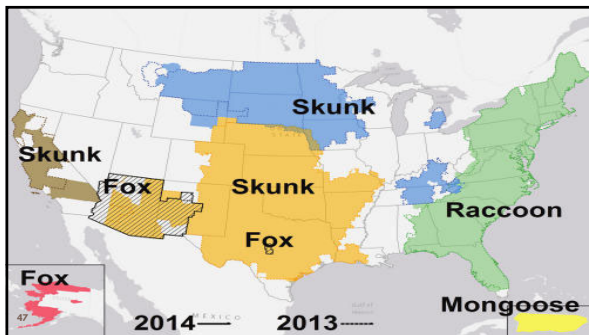

Rabies

- Encephalitic (furious) form (80%)
 - Agitation alternating with lucidity
 - Hypersalivation
 - Hydrophobia
 - Bizarre behavior
 - Disorientation, stupor, coma, death
- Paralytic (dumb) form
 - Ascending paralysis; early muscle weakness
 - Later cerebral involvement

Online Only Lectures – Encephalitis including West Nile and Rabies

Speaker: Allan Tunkel, MD

Rabies

- **Diagnosis**
 - Culture and RT-PCR of saliva
 - Immunofluorescent detection of viral antigens and RT-PCR in nuchal biopsy
 - CSF antibodies and RT-PCR
 - Brain biopsy (antigen detection/Negri bodies)
- **Therapy**
 - Supportive
 - Milwaukee Protocol has failed in 26 cases
 - Post-exposure prophylaxis (rabies immune globulin at bite site and vaccine)

CASE #4

- 22-year-old woman with no significant past medical or psychiatric history develops headache and low-grade fever followed by confusion and hallucinations
- On presentation, she is afebrile and disoriented; she has evidence of abnormal movements of her mouth and face
- CSF analysis reveals a WBC count of $20/\text{mm}^3$, with normal glucose and protein
- Brain MRI is normal

CASE #4

- EEG reveals diffuse slowing
- CSF Gram stain and cultures, and PCR for HSV are negative
- A diagnosis of autoimmune encephalitis is considered and appropriate studies sent
- CSF returns positive for antibodies to the NR1 subunit of the N-methyl-D-aspartate receptor
- Corticosteroids and IV immune globulin are initiated

QUESTION #4

Which of the following studies should now be performed?

- A. CT scan of the chest
- B. CT scan of the abdomen
- C. Carotid ultrasound
- D. Renal ultrasound
- E. Transvaginal ultrasound

ANSWER #4

Which of the following studies should now be performed?

- A. CT scan of the chest
- B. CT scan of the abdomen
- C. Carotid ultrasound
- D. Renal ultrasound
- E. **Transvaginal ultrasound**

ENCEPHALITIS

Noninfectious Etiologies

- Acute disseminated encephalomyelitis (ADEM)
 - 10-15% of encephalitis cases in US
 - Post-infectious
 - Symptoms 2-4 weeks after trigger
 - MRI bilateral asymmetric T2 hyperintensity in subcortical and deep white matter
 - Corticosteroids
- Anti-N-methyl-D-aspartate receptor (Anti-NMDAR) encephalitis

Online Only Lectures – Encephalitis including West Nile and Rabies

Speaker: Allan Tunkel, MD

Anti-NMDAR Encephalitis

- Neuronal antibody-associated encephalitis
- In California Encephalitis Project, this entity exceeded that of any single viral entity in children and was also seen in adults
- Female to male ratio of about 8:2
- 37% of patients younger than 18 years at presentation

Anti-NMDAR Encephalitis

- Abnormal behavior (psychiatric symptoms)
- Cognitive dysfunction
- Seizures
- Movement disorders (orofacial dyskinesias)
- Decreased level of consciousness
- Autonomic instability
- May be associated with ovarian teratoma (in ~50% of patients older than 18 years)

Anti-NMDAR Encephalitis

- CSF analysis
 - Mild pleocytosis (median WBC 23/mm³); normal glucose and protein
 - Specific IgG antibodies to GluN1 subunit of the NMDAR in CSF
 - Viral causes of encephalitis (e.g., HSV) are associated with development of NMDAR antibodies

Anti-NMDAR Encephalitis

- Neuroimaging
 - Abnormal in 50%, but nonspecific
 - T2 and FLAIR hyperintensity (hippocampi, cerebellar or cerebral cortex, frontobasal and insular regions, basal ganglia, brainstem)
- EEG
 - Diffuse or focal slowing
 - Occasional superimposed epileptic activity

Anti-NMDAR Encephalitis

- Therapy
 - First-line
 - Corticosteroids
 - Intravenous immunoglobulin
 - Plasma exchange
 - Second-line
 - Rituximab or cyclophosphamide
 - Female patients should be evaluated for ovarian teratoma; if present, remove
- 75% of patients have mild sequelae or fully recover; relapse in up to 24%

60

QUESTIONS

Allan R. Tunkel, MD, PhD, MACP

Email: allan_tunkel@brown.edu